SACRUM - T8

Lateral view

Anterior view



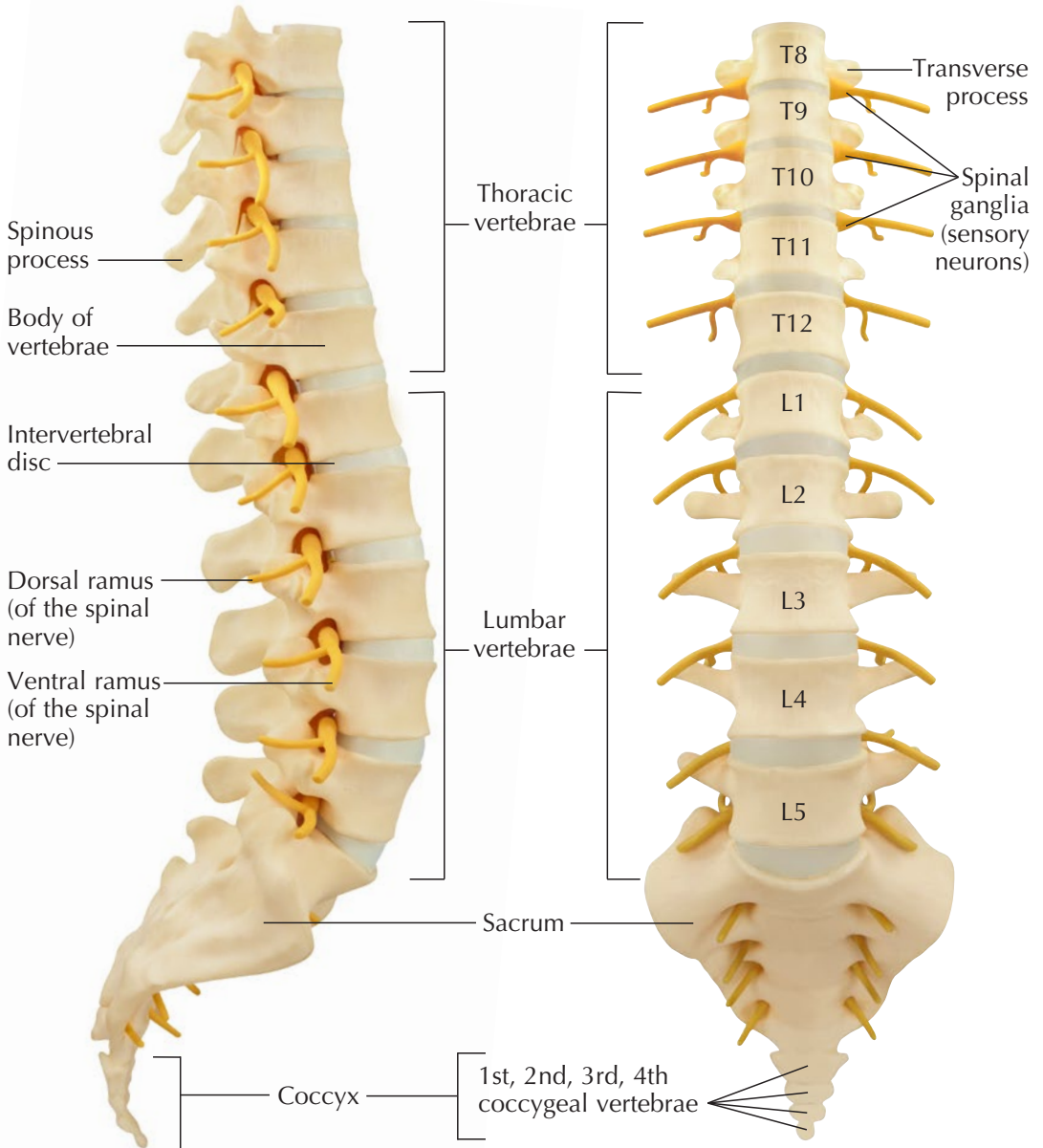

SACRUM - T8

Sacrum
anterior
inferior view



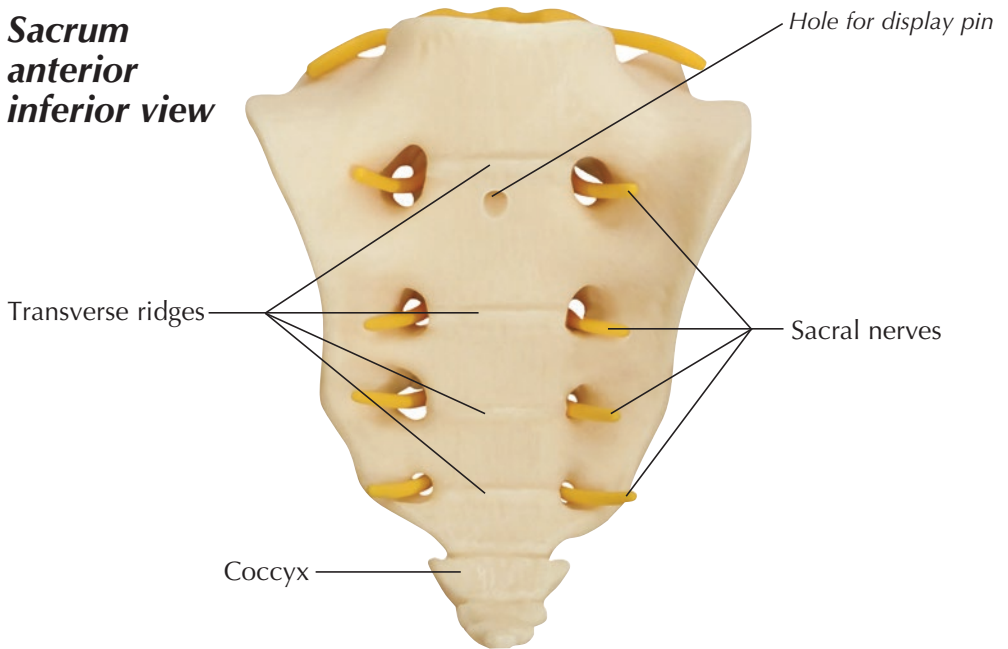

Sacrum
posterior
superior view

